



Original article

Effects of intramuscular injection of artemether \degree on the histology of the uterus and ovaries of pregnant wistar rats

A.A. Tijani^{a,*} and D.A. Adekomi^b

^aDepartment of Anatomy, College of Health Sciences, Osun State University, Osogbo, Nigeria ^bDepartment of Anatomy, Faculty of Basic Medical Sciences, University of Ilorin, Ilorin, Nigeria

^{*}Corresponding author; Department of Anatomy, College of Health Sciences, Osun State University, Osogbo, Nigeria.

ARTICLEINFO

ABSTRACT

Article history: Received 12 June 2012 Accepted 15 July 2012 Available online 17 July 2012

Keywords: Intramuscular Artemether[®] Pregnant rats Embryo loss This experiment was aimed at studying some of the histological effects of Artemether[®] on the uterus and ovaries of pregnant Wister Rats. Twelve pregnant rats were divided equally into treated and control groups. The rats in treated group received Artemether[®] while those in control group received phosphate buffered saline. Administration was intramuscular. Macroscopically, no significant differences were observed in the organs extracted in the treated and control rats. Microscopically, there is thick uterine mucosa with edematous gland and stroma with developed follicle in the ovaries of treated rats as observed 72 hours after intramuscular administration of Artemether[®]. The results of this study showed that administration of Artemether[®] intramuscularly to pregnant Wistar rats caused embryo loss.

© 2012 Sjournals. All rights reserved.

1. Introduction

Artemether[®] and it derivatives have been shown in many studies to be effective in the treatment of both acute uncomplicated and severe malaria. They induce more rapid reduction of parasetaemia than other antimalarial drugs (vanVugt *et al*, 2000) with good results being obtained with intramuscular artemether, arteether and artesunate given in multidrug resistant areas and in severe malaria (Newton and White, 1999).

Different animal studies in various parts of the world have shown that artemisinin and its derivatives given in high doses have neurotoxic effect by causing an unusual pattern of selective damage to certain brainstem nuclei (Piola *et al*, 2005; Brewer *et al*, 1994; Akinlolu *et al*, 2006). Artemisinin are clinically safe and effective but are not

recommended during first trimester of pregnancy (Longo et al, 2006). Studies in animals have shown that administration of different derivatives of artemisinin during pregnancy produced toxic effects and congenital malformation in embryo (Clark, 2009; El-Dakdoky, 2009). Single oral doses of artesunate, arteether, artemether and dihydroartemisinin to rats during a sensitive period of organogenesis caused embryo death and malformations, and extended oral dosing of monkeys also caused embryo death (Clark, 2009). Administration of artemether orally to rats in organogenetic phase of pregnancy resulted to complete fetal resorption at higher dose and resorption in few of the implants at lower dose with low incidence of skeletal retardation and reduced fetal weight (El-Dakdoky, 2009). The use of plants and plant products for medicinal purposes has been well recorded over many years of study. Plants derived medicines have been a part of the evolution of human healthcare for many years. At present, there are a huge number of medicinal plants that have already been promoted for use in primary health care (Jeeva and Mathangi, 2011), example of this includes *Qinghaosu* (Rang et al, 1995). Although, the use of Qinghaosu and its derivatives have been effective in treating acute attacks of vivax and falciparum yet several unwanted effects have been reported. Some of the unwanted side effects include; transient heart blocks, reduction in the populations of neutrophils in the blood, gait disturbances, loss of spinal cord and pain response mechanisms in animals (Dayan, 1998; Genovese et al, 1995; Rang et al, 1995). Artemether^{*} is an antimalarial drug used in the treatment of all forms of malaria. The strong efficacy of artemether to various forms of malarial parasites made its introduction and use in malarial chemotherapy globally accepted (Raji et al., 2005). Despite the increasing research and control efforts, malaria still remains one of the world's most deadly diseases (Curtis, 1993). According to Li et. al. (2002), the evidence of toxicity from the use of artemether is overwhelming. Exposed laboratory animals suffer brain lesions and neurobehavioral disorders. Despite these, artemether has been declared safe for combating malaria. With all of these in mind, this present study was undertaken to elucidate some of the short term effects of artemether on the histology of the uterus and ovaries of pregnant Wistar rats.

2. Materials and methods

2.1. Animal care and experimental design

Twelve female Wistar rats weighing between 170g and 220g were obtained from the Department of Zoology, University of Ilorin, reared under standard laboratory conditions in the Animal House of the Department of Anatomy of the University and were fed with standard rat diet (Adeshewa-Adeshola Feeds, Ede, Osun State, Nigeria) and water *ad libitum*. They were randomly divided into two groups; A and B and were super-ovulated with 0.001mg/g body weight of oral Clomiphene citrate (Gunjikar,1977) before being exposed to male rats by mass mating for 48 hours (Ludwig and Walsh, 2008). Pregnancy was confirmed with vaginal smear for sperm cells on the first day of pregnancy. 0.09mls of intramuscular Artemether[®] (British National Formulary, 2008) was given as a stating dose to rats in groups A while 0.09mls of phosphate buffered saline was given as a stating dose to rats in group B. All the rats were sacrificed on day 3 of pregnancy by cervical dislocation. Uterus and ovaries were excised and fixed in 10% formol saline for 24 hours, the uteri ovaries were observed macroscopically under magnifying lens and the tissues were processed and stained with hematoxylin and eosin (Lillie, 1965) for histological study.

3. Results and discussion

Physical observations made under the magnifying lens, no significant alterations were observed in the ovaries and uteri extracted in the treated and control rats. Histological study of the ovaries of the treated rats (Fig. 1a) under the light microscope showed the ovaries in different stages of ovarian cycle with follicular cysts and immature follicles while the ovaries of the rats the control group (Fig. 1b) were predominant of corpus luteum devoid of follicular atresia. According to Osman (1985), a follicle was considered to be undergoing atresia or to regressing whenever two or more pyknotic granulosa cells would be found in a single section or whether the oocyte showed signs of degeneration, or thinning of cumulus oophorus as purposed (Osman, 1985). Most of the follicles of the rats in the treated section were atretic and viable oocytes were histologically few in the remaining follicles. Thin layer of granulosa cells were sometimes maintained in the remaining follicles. However, the number of corpus luteum was considerably fewer than in the control.

The ovaries of rats which were administered with 0.09 mls of intramuscular injection of artemether (Fig. 1a), Graafian follicles and atretic follicles were increased. Treatment with 0.09mls of intramuscular artemether caused

a significant decrease in the number of healthy follicles with concomitant significant increase in the number of atretic follicles and accordingly the corpus luteum area was enlarged. Plowchalk *et al.* (1993) reported that the quantitative assessment of follicle number is an indicator of the normal function as well as toxic responses in the ovary. Follicles are the principle functional units of the mammalian ovary.

The uteri of the rats in group A (Fig. 2a) showed thin uterine mucosa with short and straight uterine glands when compared with the thick mucosa with edematous uterine stroma and glands as observed in group B rats (Fig 2b). The present study revealed that healthy follicles were significant decreased with concomitant significant increase atretic follicles and corpus luteum in the sections of the ovaries of the rats treated with 0.09 mls of intramuscular injection of artemether^{*}. Similar finding have been reported on the reduction of different types of healthy follicular stages with concomitant increase in the atresia in rats and mice treated with different pesticides. The outcome of this study is similar to the outcome of the studies of Iranloye and Owokunle (2008), Koc *et al*, (2009) and Al-Attar (2010).

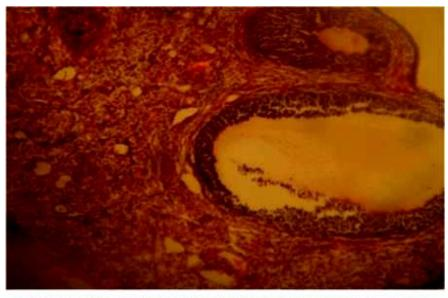

Fig. 1a: Section of the ovary of the animals treated with artemether in pregnancy showing ovarian follicles in different stages of maturations (H&E x520)

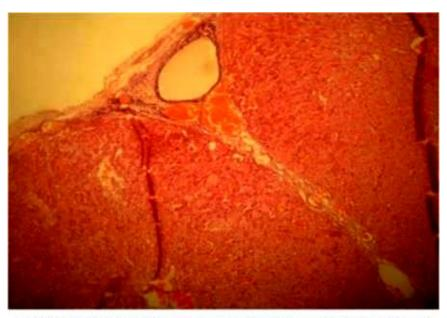

Fig 1b: Section of the ovary of the pregnant animals in the control group showing corpus luteum of pregnancy (H&E x520)

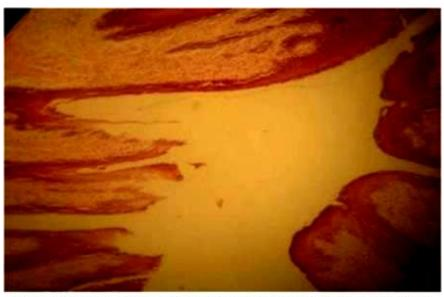

Fig. 2a: Section of the uterus of the pregnant animals treated with artemether showing thin endometrium with straight endometrial glands (H&E x520)

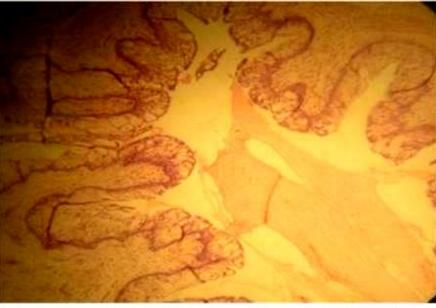

Fig 2b: Section of the uterus of the pregnant animals in the control group showing thick endometrial layer with tortuous endometrial glands (H&E x520)

4. Conclusion

It was observed in this study that the intramuscular injection of 0.09 ml of artemether[®] confers histotoxic effects on the histological profile of the uterus and ovaries of pregnant Wistar rats and as such may disrupt the functional characteristics of the studied organs in the pregnant rats.

References

- Akinlolu, A.A., Olatunde, O., Ejiwumi, A.B., 2006. The Neurotoxic Effects of Artemether on the Cytoarchitecture of the Trapezoid Nuclei of Adult Male Wistar Rats (Rattus novergicus). Int. J. Morphol. 24(4),535-540. DOI: 10.4067/S0717-95022006000500003.
- Al-Attar, A.M., 2010. Hematological, biochemical and histopathological studies on marsh frog, Rana ridibunda, naturally infected with Waltonella duboisi. Int. J. Zool. Res. 6, 199-213. DOI: 10.3923/ijzr.2010.199.213.
- Brewer, T.G., Grate, S.J., Peggins, J.O., Weina, P.J., Petras, J.M., Levine, B.S., Heiffer, M.H., Schuster, B.G., 1994. Fatal neurotoxicity of arteether and artemether. Am. J. Trop. Med. Hyg. 51, 251–259. PMID: 7943542.

British National Formulary, 2008. Pharmaceutical Press; 56th revised edition. ISBN-13, 978-0853697787.

- Clerk, R.L., 2009. Embryotoxicity of Artemisinin Antimalarial and Potential Consequencies for Use in Women in First Trimester. Reprod. Toxicol. 28(3), 285-296. DOI:10.1016/j.reprotox.2009.05.002.
- Curtis, C.F., 1994. Appropriate technology for vector control: impregnated bed nets, polystyrene beads and fly traps. Transactions of the Royal Society of Tropical Medicine and Hygiene. 88(2), 144-146. DOI: 10.1016/0035-9203(94)90268-2.
- Dayan, A.D., 1998. Neurotoxicity and artemisinin compounds do the observations in animals justify limitation of clinical use? Med. Trop. (Mars). 58, 32S–37S. PMID: 10212895.
- El-Dakdoky, M.H., 2009. Evaluation of the Developmental Toxicity of Artemether during Blastogenesis, Organogenesis and Foetal Development. Food Chem. Toxicol. 47(7), 1437 1441. PMID; 19332101.
- Genovese, R.F., Petras, J.M., Brewer, T.G., 1995. Arteether neurotoxicity in the absence of deficits in behavioral performance in rats. Ann. Trop. Med. Parasitol. 89, 447–449. PMID: 7487233.
- Gunjikar, N.V., 1977. Veterinary Composition for Inducing Esturs in Animals and Methods. US Patent 4061733.
- Iranloye, B., Owokunle, B., 2008. Effect of Garcinia kola seed extract on female reproductive functions in rats. Int. J. Pharmacol. 4, 276-281. DOI: 10.3923/ijp.2008.276.281.
- Jeeva, J.D., Mathangi, G., 2011. Hepatoprotective Effects of Cassia auriculata L. Leaf Extract On Carbon tetrachloride Intoxicated Liver Damage in Wister Albino Rats. Asian J. Biochem. 6(1), 104-112. DOI: 10.3923/ajb.2011.104.112.
- Koc, N.D., Kayhan, F.E., Sesal, C., Muslu, M.N., 2009. Dose-dependent effects of endosulfan and malathion on adult Wistar albino rat ovaries. Pak. J. Biol. Sci. 12, 498-503. DOI: 10.3923/pjbs.2009.498.503.
- Li, G.Q., Mog, S.R., Si, Y.Z., Kyle, D.E., Gettayacamin, M., Milhous, W.K., 2002. Neurotoxicity and efficacy of arteether related to its exposure times and exposure levels in rodents. Am. J. Trop. Med. Hyg. 66(5),516-525. PMID: 12201585.
- Lillie, R.D., 1965. Histopathologic Technic and Practical Histochemistry, 3rd edition, McGraw-Hill Book Co., New York.
- Longo, M., Sara, Z., Debora, M., Marco, B., Paolo, C., Jacqueline, L., 2006a. Effects of Antimalarial Drug (Dihydroartemisinin) on Rat Embryo in Vitro. Reprod. Toxi. 21(1), 83 93, PMID: 16026965.
- Longo, M., Zanoncelli, S., Torre, P.D., Riflettuto, M., Cocco, F., Pesenti, M., 2006b. In vivo and in vitro Investigation of Antimalarial Drug (Dihydroartemisinin) on Rat Embryos. Reprod. Toxi. 22(4),797-810. PMID: 16959470.
- Ludwig, A.N., Walsh, P.J., 2008. Multiple mating, sperm storage, and mating preference in *Aplysia californic*. Biolog. Bull. 215, 265 -271. www.biolbull.org.
- McGready, R., Cho, T., Cho, J.J., Simpson, J.A., Luxemburger, C., Dubowitz, L., 1998. Artemether Derivatives in the Treatment of Falciparum Malaria in Pregnancy. Transactions of the Royal Society of Tropical Medicine and Hygiene. 92, 430 433. PMID; 9850401.
- Newton, P., White, N., 1999. Malaria: new developments in treatment and prevention. Annu. Rev. Med., 50,179-192. PMID: 10073271.
- Osman, P., 1985. Rate and course of atresia during follicular development in the adult cycle rat. J. Reprod. Fert. 73(1),261-70. PMID: 4038517.
- Piola, P., Fogg, C., Bajunirwe, F., Biraro, S., Grandesso, F., Ruzagira, E., 2005. Supervised versus unsupervised intake of six-dose artemether-lumefantrine for treatment of acute, uncomplicated Plasmodium falciparum malaria in Mbarara, Uganda: a randomised trial. Lancet. 365(9469),1467-73. PMID: 15850630.
- Plowchalk, D.R., Smith, B.J., Mattison, D.R., 1993. Assessment of Toxicity to the Ovary Using Follicle Quantiation and Morphometrics. In: Methods in Toxicology: Female Reproductive Toxicology, Heindel, J.J. and R.E. Chapin (Eds.). Academic Press, San Diego, pp, 57-58.
- Raji, Y., Osonuga, I.O., Akinsomisoye, S.O., Osonuga, O.A., Mewoyeka, O.O., 2005. Gonadotoxicity Evaluation of Oral Artemisinin Derivatives in Male Rats. J. Med. Sci., 5(4), 300-306. ISSN: 1682-4474.

- Rang, H.P., Dale, M.M., Ritter, J.M., 1995. Pharmacology. 3rd Edn, Churchill Livingstone, pp, 763 and 771. ISBN: 0-443-05086-4.
- Van Vugt, M., Looareesuwan, S., Wilairatana, P., McGready, R., Villegas, L., Gathmann, I., 2000. Artemetherlumefantrine for the treatment of multidrug-resistant falciparum malaria. Trans. R. Soc. Trop. Med. Hyg. 94,545-548. PMID: 11132386.